



**PATIENT**

Lake Benelli

**PRESENTING CLINICAL SIGNS**

History: Collapsed twice with excitement.

**SPECIES**

Canine

**HOLTER MONITOR FINDINGS AND RHYTHM ASSESSMENT**

**BREED**

Weimeraner

Time analyzed	10h22 min
Mean heart rate	118bpm
Maximum heart rate	275bpm
Minimum heart rate	51bpm
VPCs	0
APCs	0

**SEX**

Male

Interpretation: Underlying normal sinus rhythm with presumably appropriate rate variation (no diary provided). No dysrhythmias appreciated.

**AGE**

4 months

Rhythm diagnosis: Sinus rhythm.

**WEIGHT**

38 lbs

**RECOMMENDATIONS**

Normal tracing with no cause for syncope identified. Consider a longer tracing (only 10 hours recorded) with an attempt to stimulate an episode, an event monitor, further work up (echocardiogram, referral, etc) based upon clinical signs.

**INTERPRETED BY**

Maggie Machen Lamy,  
DVM, DACVIM  
(Cardiology)

**IMAGES**



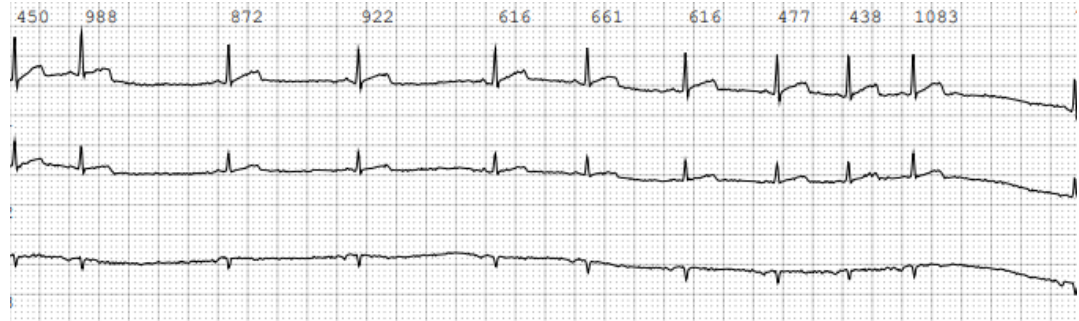

**IMAGING PERFORMED BY**

**HOSPITAL NAME**

Rockaway AH

The information and recommendations provided are based on the images presented by the referring veterinarian. No evaluation can be communicated regarding pathology that was not visible in the image/video clips provided.

Thank you for this referral. If the clinical or image interpretation does not parallel your findings or if I can be of any further assistance please contact me.

**REFERRING VET**

Dr. Maniar

**Maggie Machen Lamy, DVM**  
Diplomate of the American College of Veterinary Internal Medicine (Cardiology)  
info@sonopath.com

**INVOICE**

26898

**DATE**

10/14/22